20 yo man 3 weeks from Senegal presented with headache and 1 Plasmodium falciparum in 7,000 RBCs. Even on thick smear, no parasites seen.



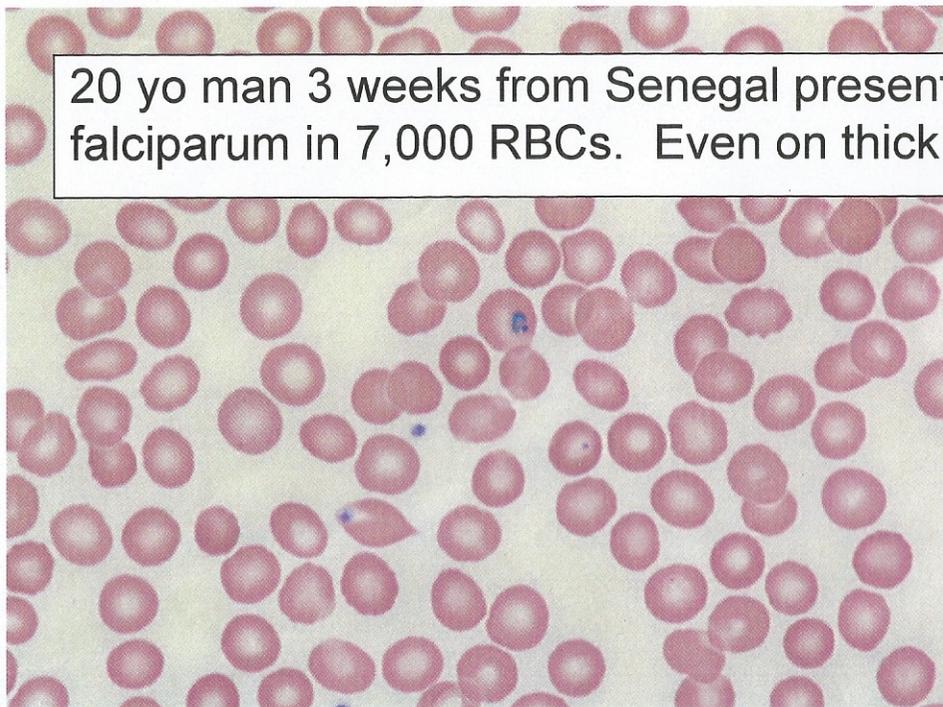

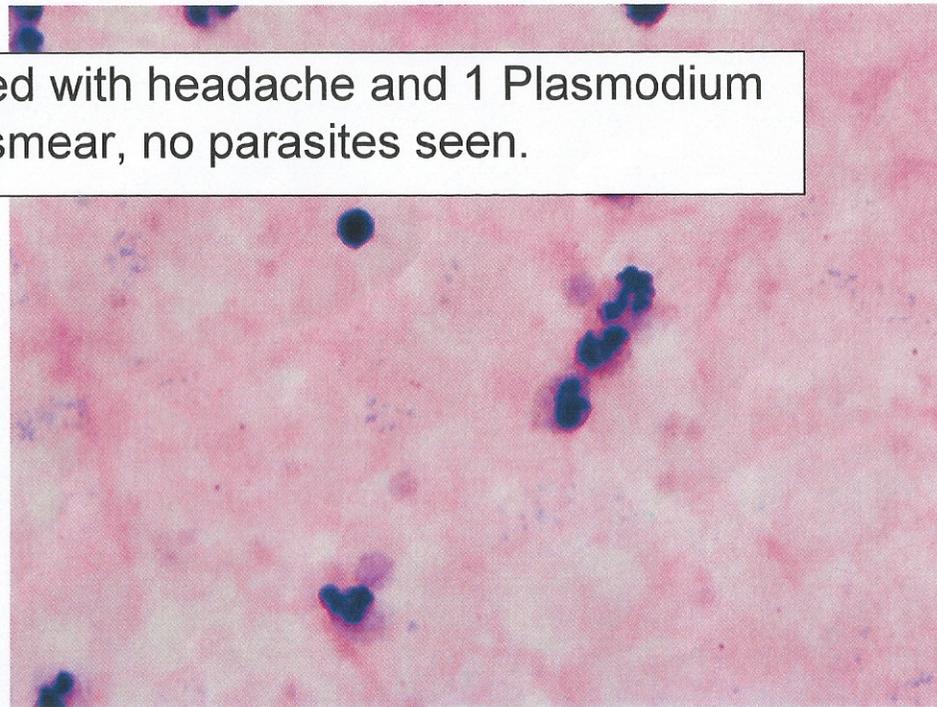

24 hours later with atovoquinone and proguanil therapy he has 10% parasitemia and massive numbers of parasites on thick smear, a 700-fold increase in infected erythrocytes.

